The expression of follicle-stimulating hormone receptor (FSHR) and nerve growth factor (NGF) in endometriomas

Susan Afshari-Stasiak¹, Christopher Kobierzycki^{2,3}, Aleksandra Piotrowska², Aleksander Rycerz^{1,4}, Jacek Wilczynski¹, Maria Szubert^{1,3*}

 ¹1st Department of Gynecology and Obstetrics, Department of Surgical Gynecology and Oncology, Medical University of Lodz, Lodz, Poland
²Division of Histology and Embryology, Department of Human Morphology and Embryology, Wroclaw Medical University, Wroclaw, Poland
³Club 35. Polish Society of Gynecologists and Obstetricians, Warsaw, Poland

⁴Department of Biostatistics and Translational Medicine, Medical University of Lodz, Poland

Submitted: 8 November 2024; Accepted: 29 March 2025 Online publication: 9 April 2025

Arch Med Sci 2025; 21 (2): 701–705 DOI: https://doi.org/10.5114/aoms/203514 Copyright © 2025 Termedia & Banach

Endometriosis is a disease caused by the presence of stromal cells and mucosal lining, similar histologically and hormonally to the eutopic endometrium, outside the uterine cavity. One of the forms of the disease, that can lead to infertility and persistent pelvic pain is an ovarian cyst called endometrioma. Despite numerous studies on endometriosis, the cause of this phenomenon is still not established. Scarce research has been done on the hormonal molecules involved in one of the essentials of endometriosis, which is the hyperestrogenism [1-3]. Falconer *et al.*, in their study, found that overexpression of estrogen receptors enhances the pro-inflammatory response [4]. The estrogen overproduction is also dependent on the other processes like FSHR expression, or FSHR-dependent mechanisms. The follicle stimulating hormone receptor (FSHR) is a receptor of the G protein superfamily located on chromosome 2 [5]. It is a polymorphic receptor affecting many pathways in the female reproductive system such as steroidogenesis and folliculogenesis [6, 7]. Despite the clear link between folliculotropin and estrogenization, there are only a few reports published on the role of FSHR in endometriosis [8, 9].

In endometriosis, the pain symptom has complex nature (receptor pain, neuropathic pain), dominantly caused by inflammation. NGF is a neutropin mainly responsible for the production of new nerve cells and the inhibition of neuronal apoptosis [10]. The role of neutropins in the reproductive system is not entirely clear, but NGF expression is detectable in the reproductive organ and pregnancy [11]. Additionally, data regarding its connection with pain in different forms of endometriosis are scarce.

To sum up, the essence of endometriosis is hyperestrogenism, low progesterone, neurovascularization, and chronic inflammation. The above mechanisms overlap, creating a vicious circle process. In this study, we focused on the expression of FSHR and NGF in endometriomas since there is a gap of knowledge regarding its influence on cyst formation and pain pathways in the course of cyst enlargement. This study was conducted using a tissue microarray (TMA) to improve quality and

*Corresponding author:

Maria Szubert 1st Department of Gynecology and Obstetrics Department of Surgical Gynecology and Oncology Medical University of Lodz 251 Pomorska St 92-213 Lodz, Poland Phone: +48 42 6804722 Fax: +48 42 6804662 E-mail: maria.szubert@umed. lodz.pl



Attribution-NonCommercial-ShareAlike 4.0 International (CC BY -NC -SA 4.0). License (http://creativecommons.org/licenses/by-nc-sa/4.0/)

Creative Commons licenses: This is an Open Access article distributed under the terms of the Creative Commons

accuracy for further immunohistochemical (IHC) analyses [12].

Methods. Patients selection. A total of 101 patients were included in the study, operated on due to ultrasound diagnosis of benign ovarian cysts and accompanying symptoms, within the years 2018-2020. Patients of childbearing age at the time of surgery and patients in the first phase of their menstrual cycle were randomly selected for the study after signing informed consent. Those who did not meet the inclusion criteria (benign ovarian cyst, age 18-50, the first phase of the menstrual cycle, informed consent signed), met the exclusion criteria or had incomplete data were excluded from the study. A gualification for laparoscopy was beyond the study assessment. Exclusion criteria were as follows: patients in the second phase of the menstrual cycle according to menstrual dating (\geq 14 days of the cycle), patients on hormonal therapy during hospital stay, patients after hysterectomy, and patients receiving chemotherapy or other systemic treatment. Also patients with suspicious or malignant lesions according to intraoperative pathology reports were excluded from the study.

The detailed group distribution was as follows: the study group (SG) comprised 45 patients with endometrioma, whereas the control group (CG) comprised 56 patients diagnosed with a different type of the ovarian cyst (dermoid, serous, follicular, hemorrhagic, simple, mucinous cyst). Among the examined women, 61 patients were diagnosed intraoperatively with any form of endometriosis: endometrioma (endometrial ovarian cysts – EOC), or endometrioma and peritoneal endometriosis (PE) (EOC + PE) or diagnosed with peritoneal endometriosis and accompanied ovar-

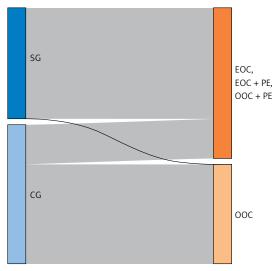

Figure 1. Sankey diagram – the distribution of endometriosis in the study group (SG = 45), the control group (CG = 56). Endometriosis = EOC + (EOC + PE) + (OOC + PE)

ian cyst of other origin (other ovarain cyst – OOC) (OOC + PE). In 40 patients, endometriosis was not diagnosed.

Summing up, we created two divisions for further analysis. The first was made up of patients primarily qualified as SG (endometrioma) and CG (non-endometrioma). The other consisted of patients with diagnosis of any type of endometriosis: EOC, EOC + PE, and OOC + PE related to patients with OOC without diagnosis of endometriosis (OOC).

The distribution of patients is presented in Figure 1.

The postoperative, second histopathological examination consisted of routine HE stainings to verify the initial diagnosis, evaluate the representativeness of the sample, as well as to assess the possibility of TMA preparation. A TMA performance and IHC reactions were conducted at the Department of Histology and Embryology of the Wroclaw Medical University as described below. The study was approved by the Bioethics Committee of the Medical University of Lodz (RNN/168/18/KE).

Tissue microarray method (TMA) and immunochemistry (IHC). A hematoxylin-and-eosin-stained (HE) 6 μ m thick paraffin sections were prepared to verify the histopathological diagnosis and assess the suitability of the samples for further analysis. All further steps were performed as described by Ciesielska *et al.* [12]. Available slides were digitized by the histological scanner Pannoramic MIDI (3DHistech, Sysmex Suisse AG, Horgen, Switzerland). Then, for TMA construction, from the corresponding paraffin donor blocks, triplicate tissue core punches (2 mm) for every case were obtained (TMA Grand Master; 3DHistech). Immunochemistry was performed on 4 μ m paraffin sections from the TMA blocks.

Evaluation of the IHC reactions. The expression of both tested proteins was cytoplasmic and was assessed with the usage of Pannoramic Viewer Digital image. The analysis was carried out by two independent researchers using immunoreactive scale (IRS) by Remmele and Stegner [13]. This scale uses the percentage of positively stained cells (A) and the staining intensity of the reaction (B). The final result is the product of these two parameters (A × B).

Statistical analysis. Statistical analysis was performed using RStudio 4.2.0. *P*-values < 0.05 were considered statistically significant. The Shapiro-Wilk test was used to check results for normal distribution. None of the investigated variables showed normal distribution. The Mann-Whitney-Wilcoxon test and Kruskal-Wallis tests were used to investigate differences between groups of continuous variables. To compare qualitative fea-

Parameter	SG median (25–75%)	CG median (25–75%)	<i>P</i> -value
Patients' age	31 (28–37)	34 (27.5–40.5)	0.1675
BMI [kg/m ²]	21.89 (19.9–26.64)	22.7 (21.3–25.5)	0.4728
Cyst diameter [cm]	4 (2–5)	3.75 (1.5–7)	0.6837
Menarche [age]	13 (12–14)	13 (12–14)	0.7856
Menstruation length [days]	5 (4.5–6)	5 (4–5.5)	0.3004
Menstrual cycle length [days]	28 (28–29.5)	28 (28–30)	0.5731
Pregnancies [number]	0 (0-1)	0 (0-1)	0.5582
Spontaneous deliveries [number]	0 (0–0)	0 (0-1)	0.3235
Dysmenorrhea [VAS > 3, number of patients with YES]	28 (62.22%)	14 (25.00%)	0.0002
Pelvic pain before menstruation [VAS > 3, number of patients with YES]	19 (42.22%)	8 (14.29%)	0.0016
Non-specific symptoms [persistent pain, constipation, diarrhea; number of patients with YES]	2 (4.44%)	0 (0.00%)	0.1111
IRS FSH-R scale	4.69 (3.06–7)	3.52 (2.07–5.03)	0.0072
IRS NGF scale	2.25 (1.41–3.17)	1.78 (1.17–3)	0.2050

Table I. Characteristics of the studied population. SG = study group = endometrioma (n = 45), CG = control group = other ovarian cyst, n = 61; p-value < 0.05 considered as statistically significant

tures, χ^2 test was used whereas to compare linear relations, Pearson correlation coefficient was used.

Results. The characteristics of the groups are presented in Table I.

The study presented a stronger FSHR expression in SG vs. CG (p = 0.0072) and simultaneously in subgroups EOC + PE vs. OOC (p = 0.011) – Figure 2.

Since some patients from the control group were also diagnosed with peritoneal endometriosis (intraoperative diagnosis), we decided to differentiate patients into four subgroups to assess them in detail. All four groups were then compared and a statistically significant difference was observed (p = 0.046). A post-hoc analysis showed a significantly stronger FSHR expression in SG vs. CG (p = 0.049) and in EOC + PE vs. OOC (p = 0.011). No significant differences were observed among the remaining groups.

The NGF expression analysis showed no significant differences in the studied groups: SG vs. CG (p = 0.2), EOC + PE vs. OOC (p = 0.092) – Figure 2. Subgroups were compared as in the case of FSHR and no significant differences were observed in NGF expression (p = 0.32), with the tendency near/close to significance between EOC + PE vs. OOC (p = 0.092).

As suspected, painful menstruation was reported more often by patients with diagnosed EOC (62.22%, n = 28, p = 0.0002) and EOC + PE (57.38%, n = 35, p < 0.0001). Pain was the only factor that significantly differentiated groups (Table I).

Relations between FSHR and NGF expression and the cyst diameter were also analyzed with

no statistically significant correlation observed. The study included also multiple additional variables, such as age, BMI, menstruation history (menarche, cycle, length), and conception history (pregnancies, miscarriages, delivery type, infertility). Correlation was used to compare the studied variables, yet no statistically significant correlations were observed between these variables and the sizes of cysts nor FSHR and NGF expressions.

Discussion. Previous studies on FSHR proved that endometrial foci behave like ovarian tissue. there is an isolated overproduction of estrogen, folliculotropin and aromatase, which secondarily increases the local production of the above-mentioned hormones [8-10]. To the authors' knowledge, this study is among the first ones that evaluate FSHR and NGF expression in ovarian cysts of varied origins by TMA technique. Even though ovarian cysts are quite common during reproductive age, with the predominant occurrence of endometrial findings in the late reproductive period, there are only scarce data on the differences in their molecular print [14]. This knowledge enables an understanding of pain pathogenesis and endocrine disorders in endometriosis which can directly help individualize the therapy. In our study a higher FSHR expression was observed in the cyst wall of endometriosis patients' group vs. control group what confirms its role in local endocrine regulation. Robin et al. were one of the first researchers that described the role of FSHR in endometriosis, but not in endometriomas [8]. Another study involving FSHR was carried out by

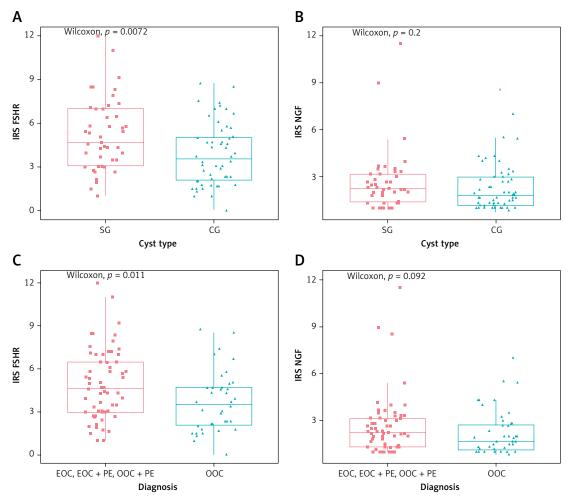

Figure 2. The immunohistochemical expression of the follicle-stimulating hormone receptor (FSHR) in main groups SG and CG (A) as well as of the nerve growth factor (NGF) in SG and CG (B). C – expression of the follicle-stimulating hormone receptor (FSHR) in subgroups: endometriosis vs. OOC; D – expression of NGF in subgroups: endometriosis vs. OOC;

Ponikwicka-Tyszko et al. [9]. They confirmed the FSHR role in hyperestrogenism in deep endometrial foci where its increased expression elevated aromatase activity, thus estrogen production. As in the case of Robin et al., their study confirmed FSHR expression in healthy patients' endometrium and proved expression differentiation depending on the menstrual cycle phases. Based on this knowledge, we chose only patients in the first phase of the cycle to our study. The NGF and FSHR correlation described in the literature and the vicious circle phenomenon, e.g. FSHR overexpression results in hyperestrogenism, constitute an important finding [15, 16]. Hyperestrogenism and active inflammation intensify NGF expression. Neutropin overexpression increases the creation of new foci and new neural and vascular interactions among the foci. The role of NGF has already been widely studied in endometriosis pathogenesis in multiple contexts, yet the authors were the first ones to compare its expression in various types of ovarian cysts.

The TMA method used in the study contributed to the elimination of random tissue selection without endometriosis foci since they could bring nonobjective data. An indisputable advantage of the technique is the possibility to choose a small tissue part, which in the case of small lesions is important, and also protects the preparation against damage. Moreover, the method allowed for simultaneous study of specimens' expression from many patients, thus standarizing the reaction environment [12, 13]. However, results obtained in the TMA technique should be also confirmed by molecular methods and the lack of them can be considered as a major limitation of the study.

In conclusion, even though FSHR expression in endometrioma is not correlated with endometriosis symptoms, its role in the formation of the cysts is undisputed. Since antibodies against FSHR are already used in *in vitro* studies in ovarian cancer, maybe targeting this receptor in endometriomas could also provide a new way for conservative management of endometriosis [17, 18]. Undoubtedly, further investigations are necessary to create tailored, effective, and affordable therapies for endometriosis as well as for endometriosis-associated infertility.

Funding

This project was covered by funds from the 1st Department of Gynecology and Obstetrics, Medical University of Lodz, Poland.

Ethical approval

The study was approved by the Bioethics Committee of the Medical University of Lodz – RNN/168/18/KE.

Conflict of interest

The authors declare no conflict of interest.

References

- 1. Falcone T, Flyckt R. Clinical management of endometriosis. Obstet Gynecol 2018; 131: 557-71.
- Arnal JF, Lenfant F, Metivier R, et al. Membrane and nuclear estrogen receptor alpha actions: from tissue specificity to medical implications. Physiol Rev 2017; 97: 1045-87.
- 3. Tang ZR, Zhang R, Lian ZX, et al. Estrogen-receptor expression and function in female reproductive disease. Cells 2019; 8: 1123.
- 4. Falconer H, Mwenda JM, Chai DC, et al. Treatment with anti-TNF monoclonal antibody (c5N) reduces the extent of induced endometriosis in the baboon. Hum Reprod 2006; 21: 1856-62.
- Lussiana C, Guani B, Mari C, et al. Mutations and polymorphisms of the FSH Receptor (FSHR) gene: clinical implications in female fecundity and molecular biology of FSHR protein and gene. Obstet Gynecol Surv 2008; 63: 785-95.
- Ulloa-Aguirre A, Zariñán T, Jardón-Valadez E, Gutiérrez-Sagal R, Dias JA. Structure-function relationships of the follicle-stimulating hormone receptor. Front Endocrinol 2018; 9: 707.
- 7. Bhartiya D, Patel H. An overview of FSH-FSHR biology and explaining the existing conundrums. J Ovarian Res 2021; 14: 144.
- 8. Robin B, Planeix F, Sastre-Garau X, et al. Follicle-stimulating hormone receptor expression in endometriotic lesions and the associated vasculature: an immunohistochemical study. Reprod Sci 2016; 23: 885-91.
- 9. Ponikwicka-Tyszko D, Chrusciel M, Stelmaszewska J, et al. Functional expression of FSH receptor in endometriotic lesions. J Clin Endocrinol Metab 2016; 101: 2892-904.
- Pezet S, McMahon SB. Neurotrophins: mediators and modulators of pain. Annu Rev Neurosci 2006; 29: 507-38.
- 11. Linher-Melville K, Li J. The roles of glial cell line-derived neurotrophic factor, brain-derived neurotrophic factor and nerve growth factor during the final stage of folliculogenesis: a focus on oocyte maturation. Reproduction 2013; 145: R43-54.
- 12. Ciesielska U, Piotrowska A, Kobierzycki C, et al. Comparison of TMA technique and routine whole slide analysis in evaluation of proliferative markers expression in la-

ryngeal squamous cell cancer. In Vivo (Brooklyn) 2020; 34: 3263-70.

- 13. Remmele W, Stegner HS. Recommendation for uniform definition of an immunoreactive score (IRS) for immunohistochemical estrogen receptor detection (ER-ICA) in breast cancer tissue. Pathologe 1987; 8: 138-40.
- 14. Nowak M, Janas Ł, Soja M, et al. Chemokine expression in patients with ovarian cancer or benign ovarian tumors. Arch Med Sci 2021; 18: 682-9.
- 15. Bianco B, Loureiro FA, Trevisan CM, et al. Effects of *FSHR* and *FSHB* variants on hormonal profile and reproductive outcomes of infertile women with endometriosis. Front Endocrinol 2021; 12: 760616.
- 16. Rahmioglu N, Mortlock S, Ghiasi M, et al. The genetic basis of endometriosis and comorbidity with other pain and inflammatory conditions. Nat Genet 2023; 55: 423-36.
- 17. Bordoloi D, Bhojnagarwala PS, Perales-Puchalt A, et al. A mAb against surface-expressed FSHR engineered to engage adaptive immunity for ovarian cancer immunotherapy. JCl Insight 2022; 22: e162553.
- 18. Prabhudesai KS, Raje S, Dhamanaskar A, et al. Identification and in vivo validation of a 9-mer peptide derived from FSH β with FSHR antagonist activity. Peptides 2020; 132: 170367.